

Iliac Crest

Iliac Fossa

Anterior Superior  
Iliac Spine

Anterior Inferior  
Iliac Spine

Posterior Superior  
Iliac Spine

Posterior Inferior  
Iliac Spine

Greater Sciatic Notch

Lesser Sciatic Notch

Arcuate Line

Inferior Pubic Ramus

Arcular Surface

Superior Pubic Ramus



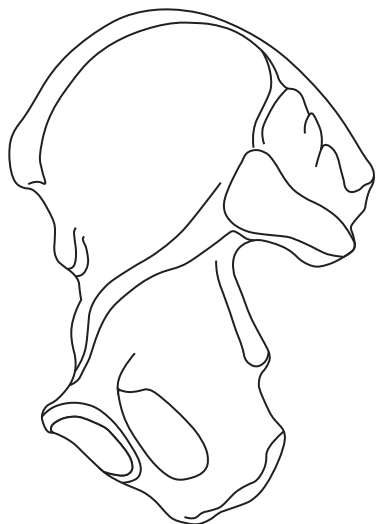

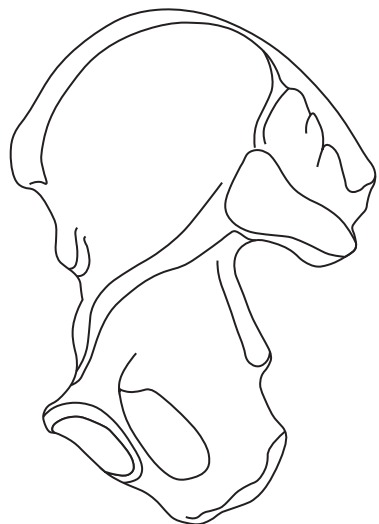

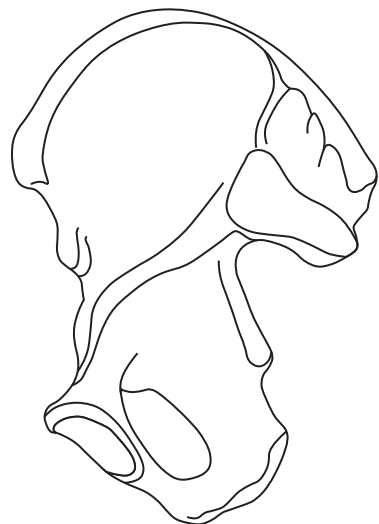

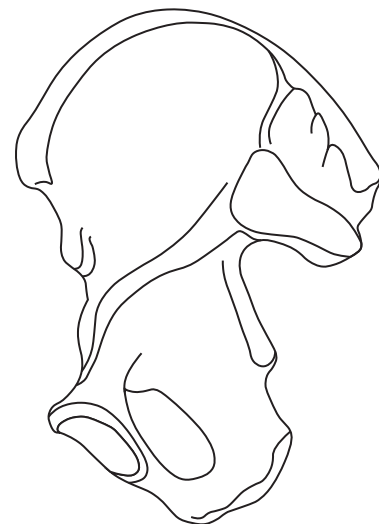

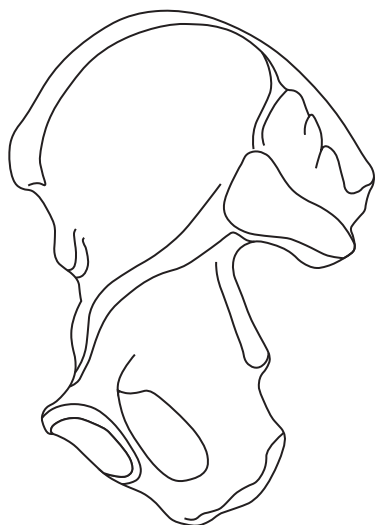

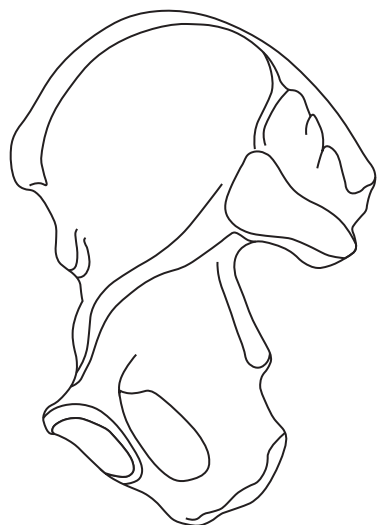

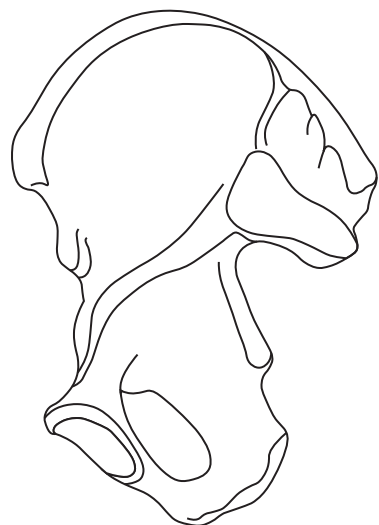

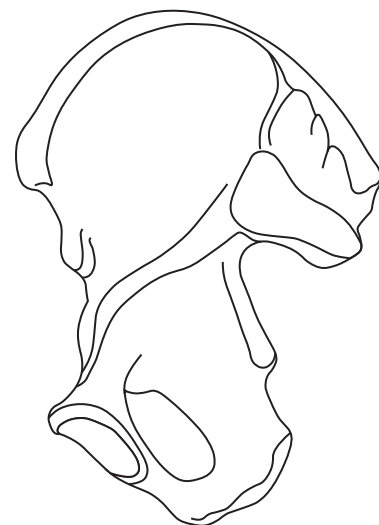

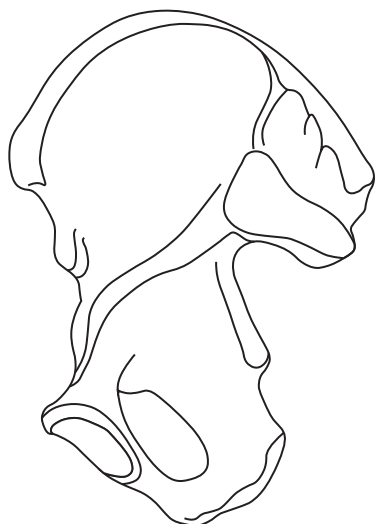

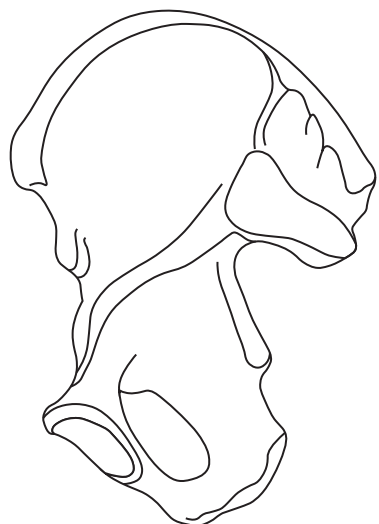

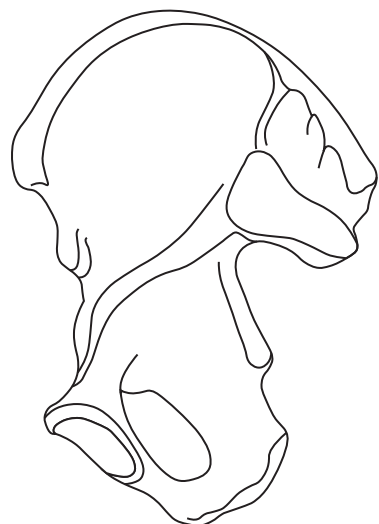

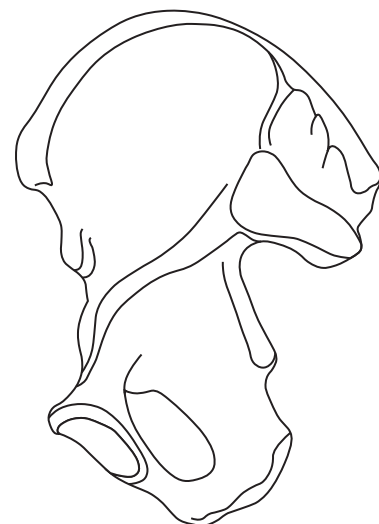

Oburator Foramen

Pubic Tubercle

Ishial Spine

Body of Ischium

Ischial Tuberosity

Ramus of Ischium

Pectineal Line

Symphysical Surface