

Iliac Crest

Anterior Superior
Iliac Spine

Ischial Tuberosity

Anterior Inferior
Iliac Spine

Lunate Surface

Acetabulum

Pubic Crest

Superior Pubic Ramus

Pubic Tubercle

Inferior Pubic Ramus

Oburator Foramen

Ramus of Ischium



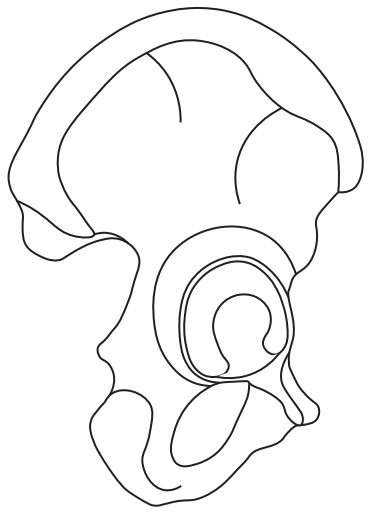

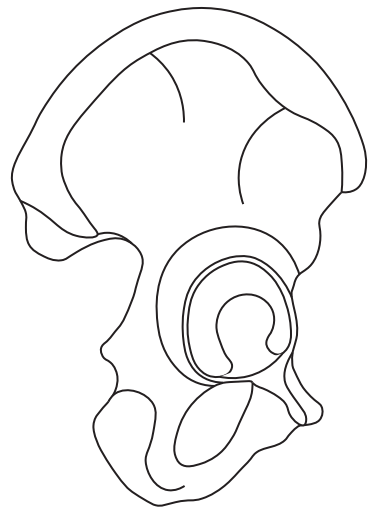

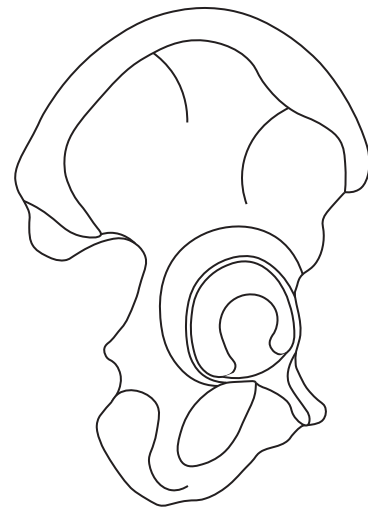

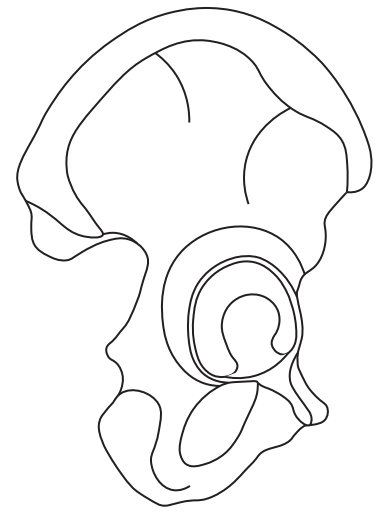

Ischial Spine

Ischium

Lesser Sciatic Notch

Greater Siatic Notch