



Scaphoid

Triquetrum

Trapezium

Capitate

Distal Phalanx

Proximal Phalanx

Ulna

Lunate

Pisiform

Trapezoid

Hamate

Middle Phalanx



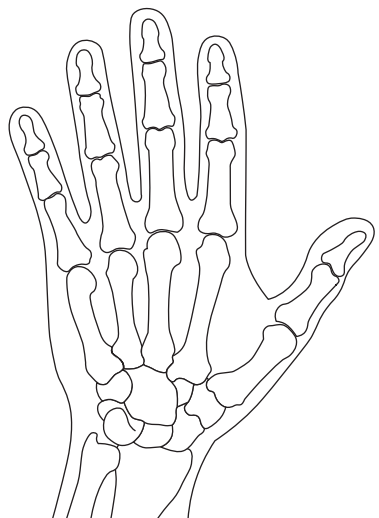

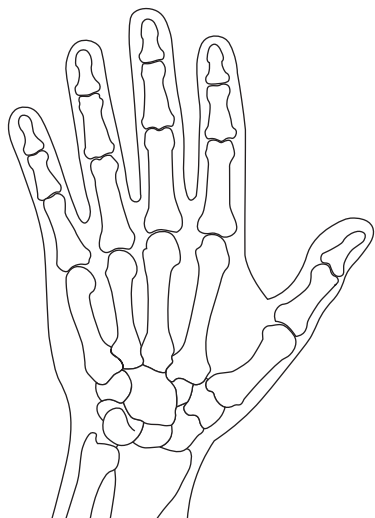

Metacarpal bones

Radius