

Hard Palate

Sphenoid Bone

Palantine Bone

Vomer

Maxilla

Temporal Bone

Mandibular Fossa

Styloid Process

Zygomatic Process

Mastoid Process

Parietal Bone

Occipital Bone



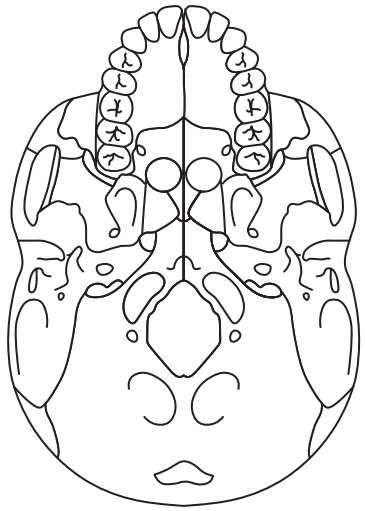

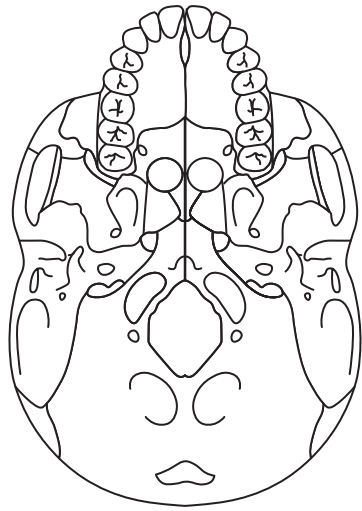

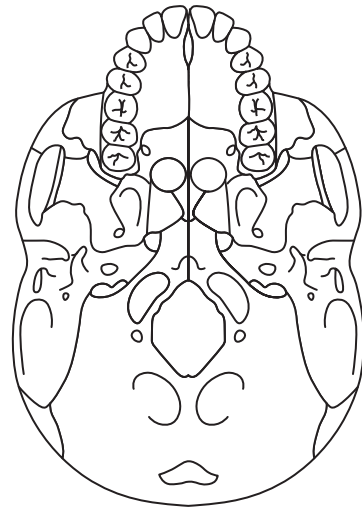

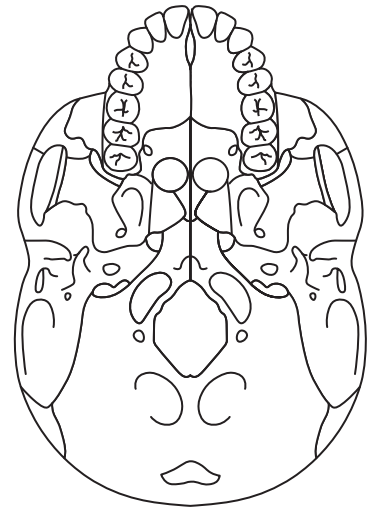

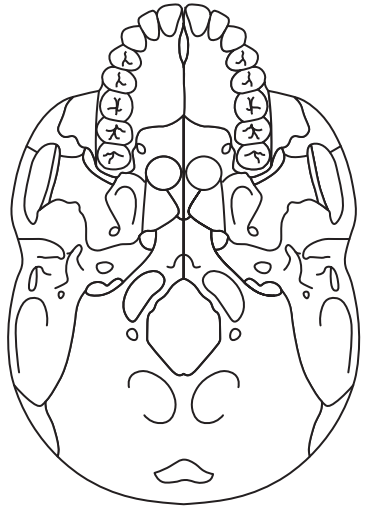

Foramen Magnum

Jugular Foramen

Occipital Condyle

Carotid Canal

Foramen Ovale