

Fibula

Tibia

Head

Neck

Shaft

Articular Facet

Lateral Condyle

Medial Condyle

Superior Tibiofibular Joint

Fibular Articular Facet

Anterior Border

Interosseous Borders



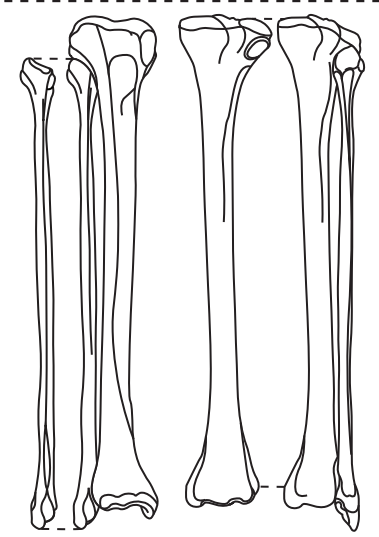

Intercondylar Eminence

Fibular Notch

Medial Malleolus

Inferior Tibiofibular Joint

Lateral Malleolus

Inferior Articular Surface

Tibial Tuberosity