



Surgical Neck

Anatomical Neck

Lesser Tubercle

Greater Tubercle

Head

Shaft

Intertubercular Sulcus

Deltoid Tuberosity

Coronoid Fossa

Radial Groove

Radial Fossa

Lateral Epicondyle



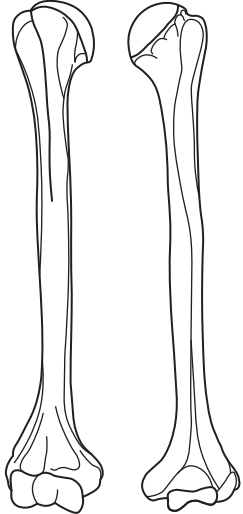

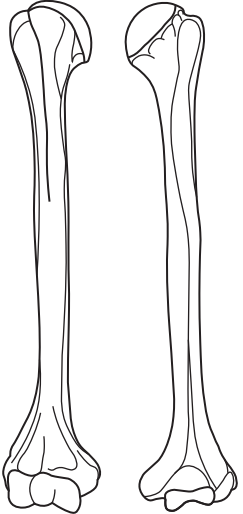

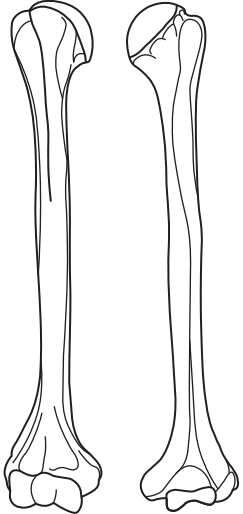

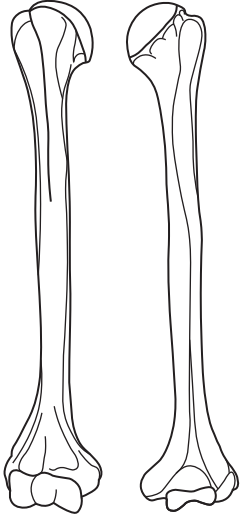

Medial Epicondyle

Capitulum

Olecranon Fossa

Trochlea