

Sacroiliac Joint

Sacrum

Iliac Fossa

Obturator Foramen

Pelvic Brim

Iliac Crest

Pubic Tubercle

Pubis

Coccyx

Pubic Symphysis

Pelvic Inlet

Acetabulum



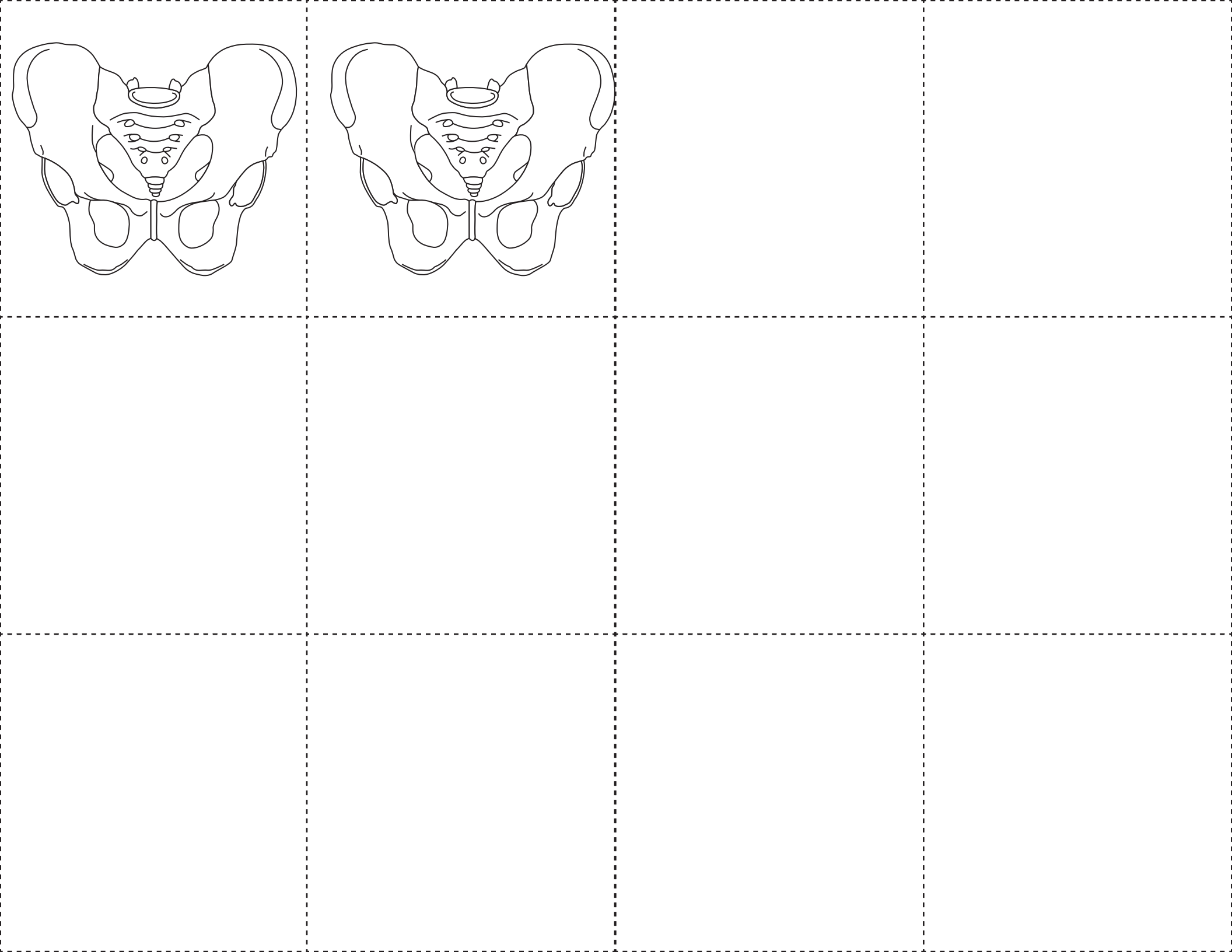

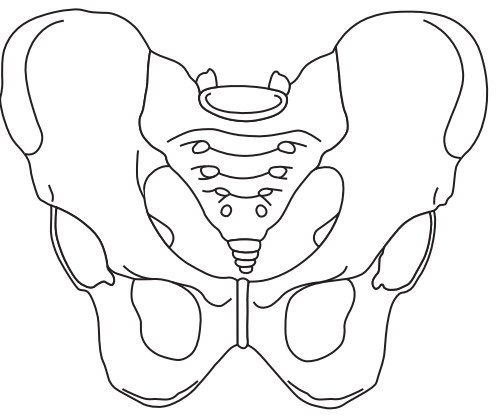

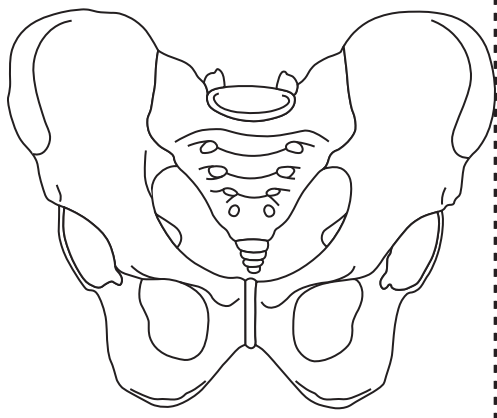

Ischium

Ilium