



Retina

Sclera

Fovea Centralis

Blood Vessels

Anterior Cavity

Ora Serrata

Vitreous Humour

Cilliary Body

Lens

Pupil

Suspensory Ligament

Cornea



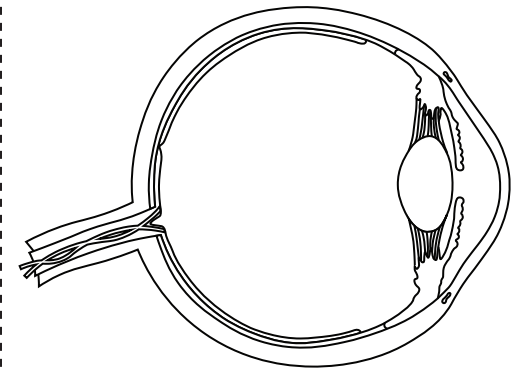

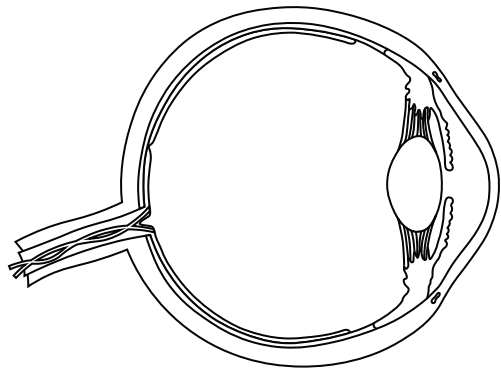

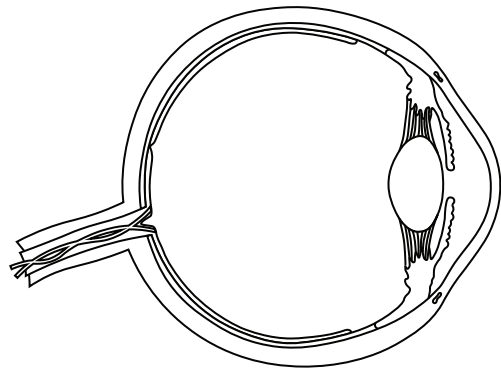

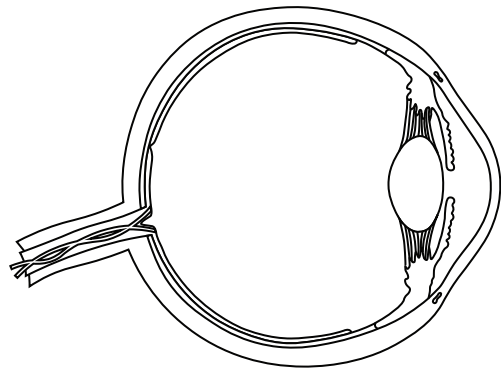

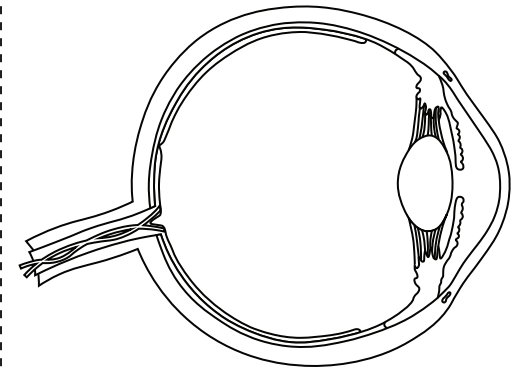

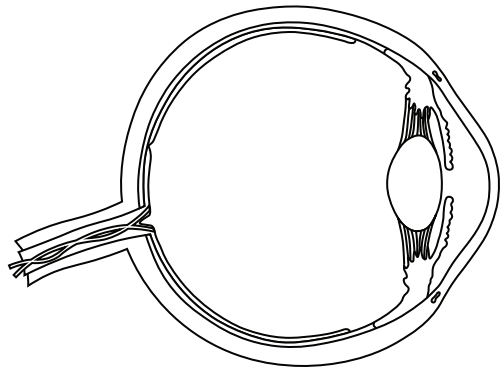

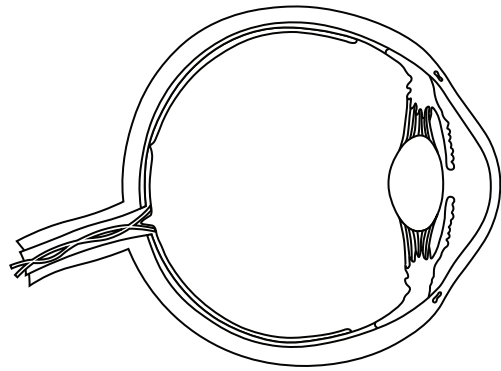

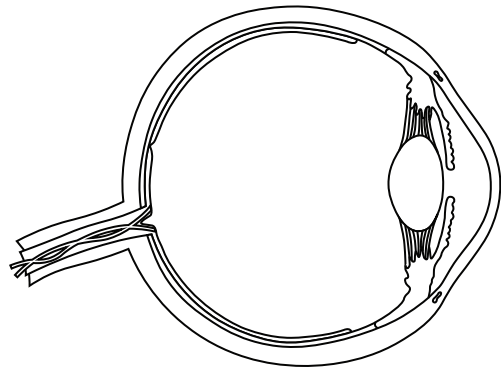

Choroid

Macula Lutea

Optic Nerve

Optic Disk

Posterior Cavity

Scleral Venous Sinus

Aqueous Humour

Iris