

Anterior  
Communicating Artery

Infundibulum

Optic Chiasm

Anterior Inferior  
Cerebellar Artery

Anterior Spinal Artery

Posterior Inferior  
Cerebellar Artery

Basilar Artery

Vertebral Artery

Superior Cerebral Artery

Posterior Cerebral Artery

Middle Cerebral Artery

Posterior  
Communicating Artery



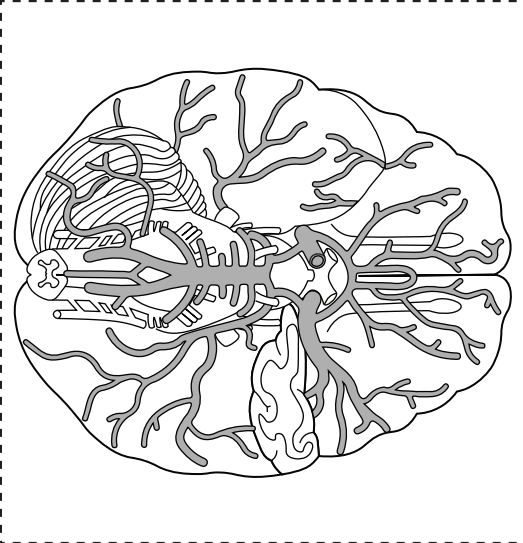

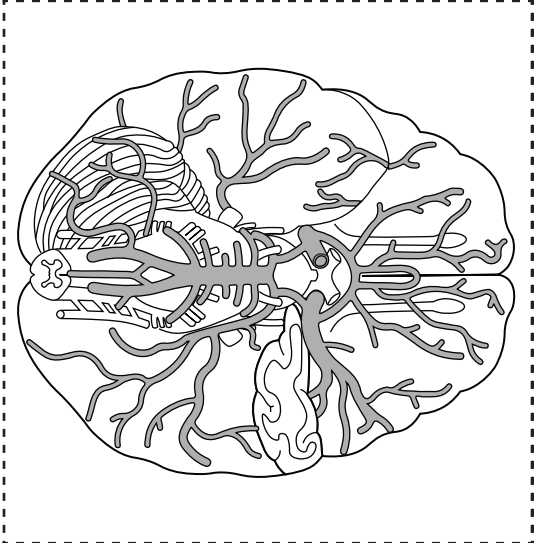

Anterior Cerebral Artery

Internal Carotid Artery