



Adductor Magnus

Semimembranosus

Semitendinosus

Triceps Branchii

Occipitofrontalis

Biceps Femoris

Extensor Digitorum

Extensor Carpi Ulnaris

Gastrocnemius

Gluteus Maximus

Gluteus Medius

Latissimus Dorsi



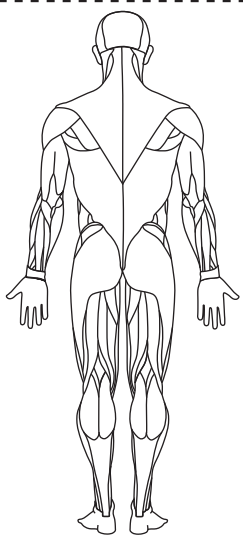

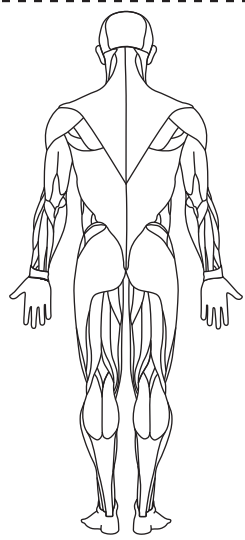

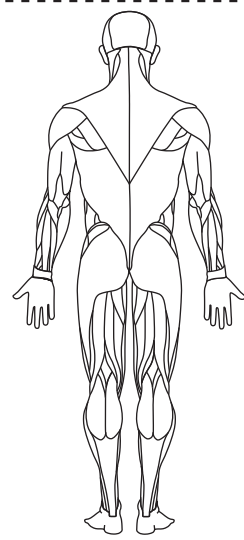

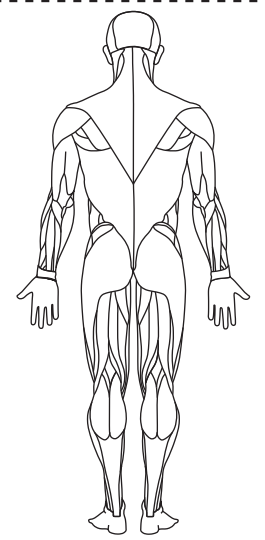

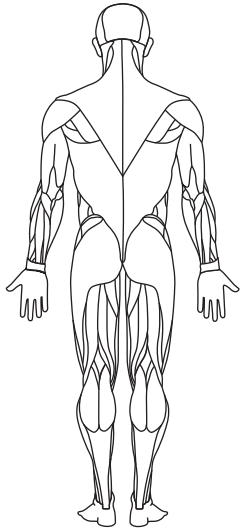

Trapezius

Teres Minor

Sternocleidomastoid

Deltoid

Teres Major