



Gracilis

Semispinalis Capitis

Splenius Capitis

Splenius Cervicis

Levator Scapulae

Rhomboid Minor

Supraspinatus

Infraspinatus

Rhomboid Major

Teres Minor

Serratus Anterior

Teres Major



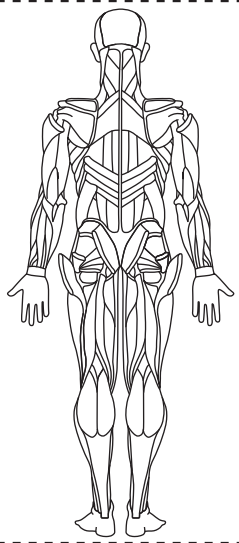

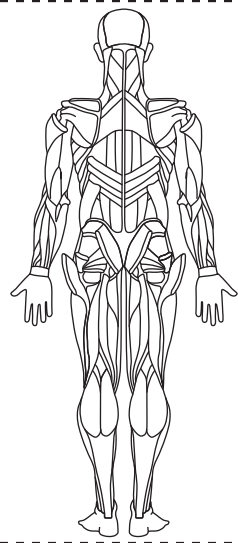

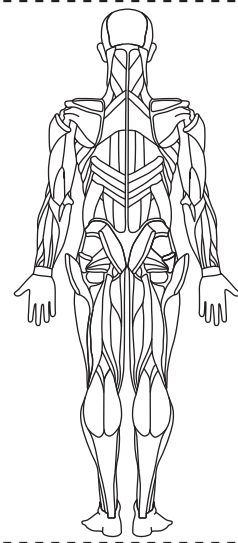

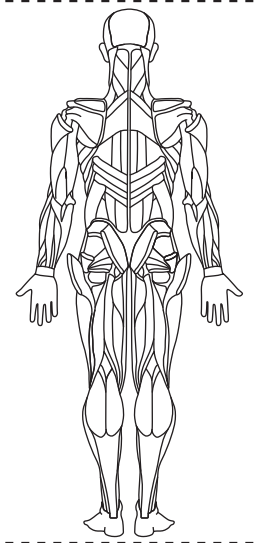

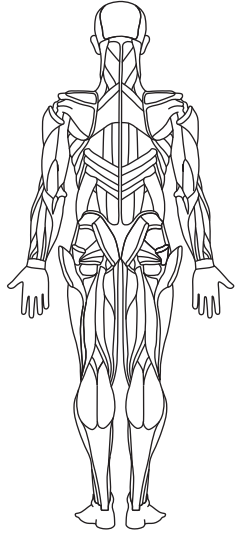

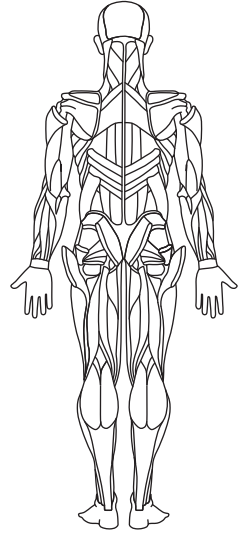

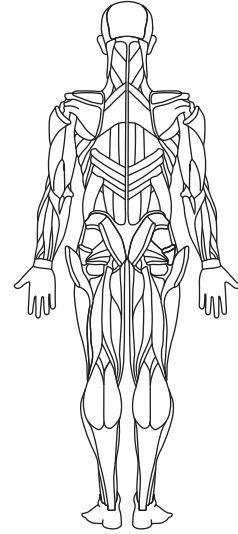

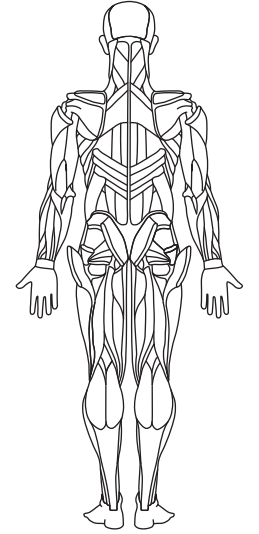

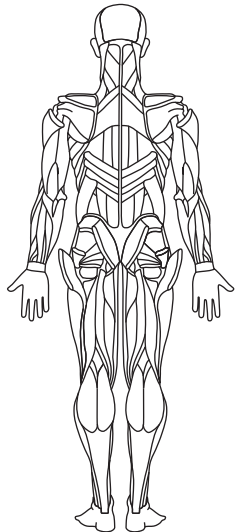

Gluteus Medius

Erector Spinae

Serratus Posterior Inferior

Internal Oblique

External Oblique

Quadratus Femoris

Soleus

Gluteus Minimus

Piriformis