



Sternocleidomastoid

Sternohyoid

External Oblique

Vastus Intermedius

Pectoralis Minor

Transversus Abdominis

Pectineus

Vastus Lateralis

Serratus Anterior

Internal Intercostal

Vastus Medialis

External Intercostal



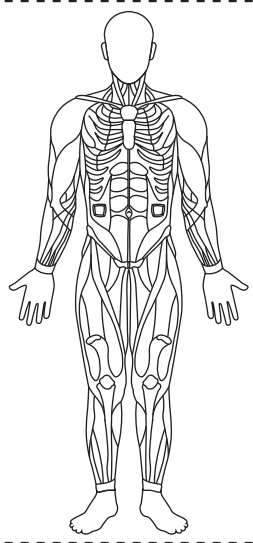

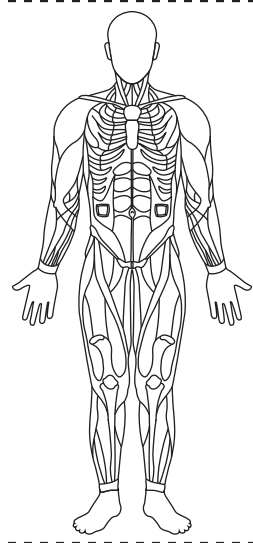

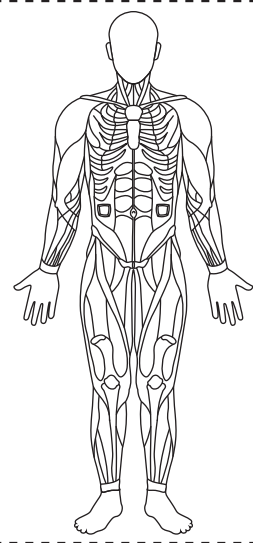

Rectus Abdominis

Internal Oblique

Iliopsoas