



Epicranius: Frontalis

Epicranius Aponeurosis

Procerus

Mentalis

Temporalis

Nasalis

Depressor Anguli Oris

Orbicularis Oris

Sternocleidomastoid

Buccinator

Levator Anguli Oris

Zygomaticus Minor



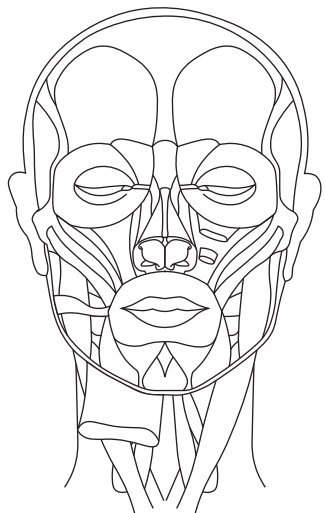

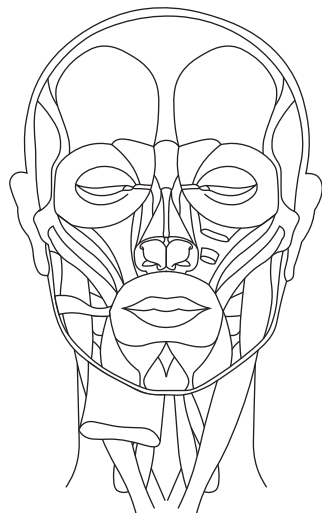

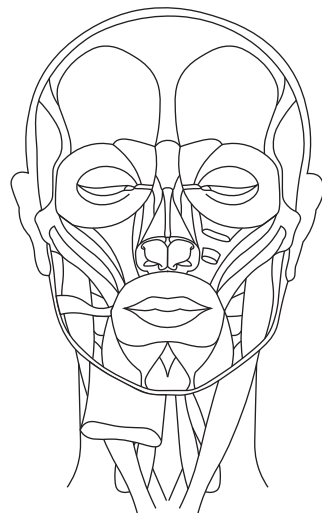

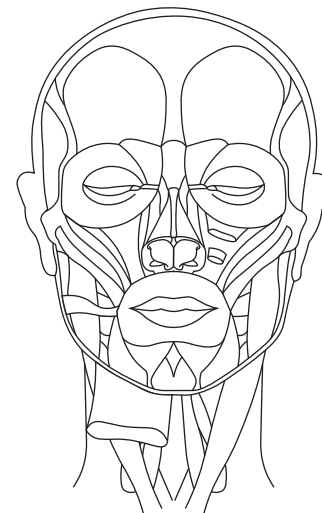

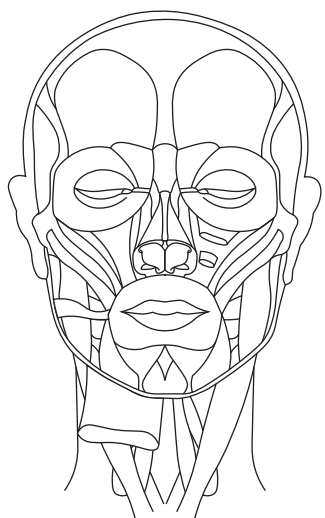

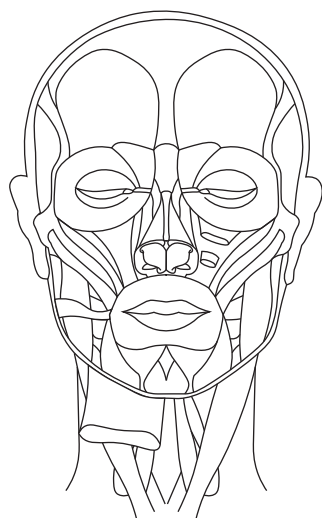

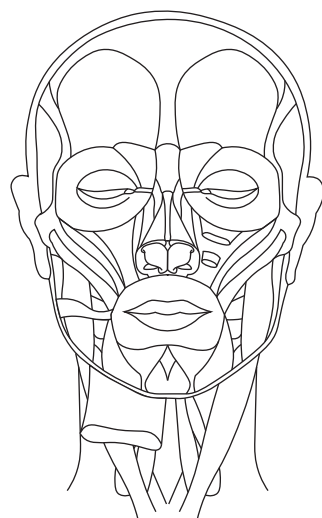

Depressor Labii Inferioris

Orbicularis Oculi

Zygomaticus Major

Levator Labii Superioris

Masseter

Risorius

Platysma