

Superior Lip

Inferior Labial
Frenulum

Palatine
Tonsils

Gingivae

Inferior Lip

Superior Labial
Frenulum

Palatine
Raphe

Posterior
Wall of
Oropharynx

Uvula

Lingual
Frenulum

Palatoglossal
arch

Palatopharyngeal
Arch



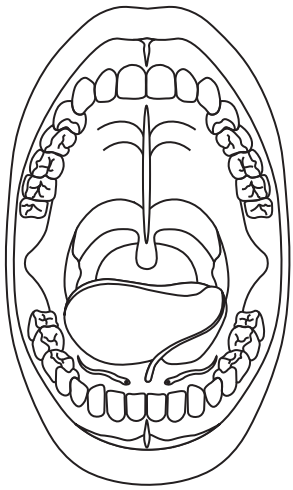

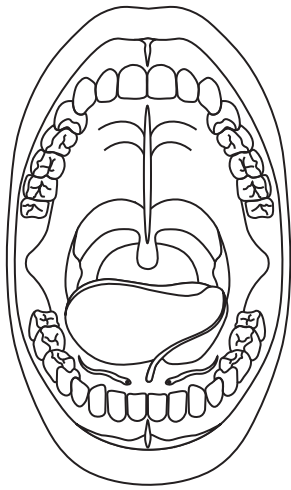

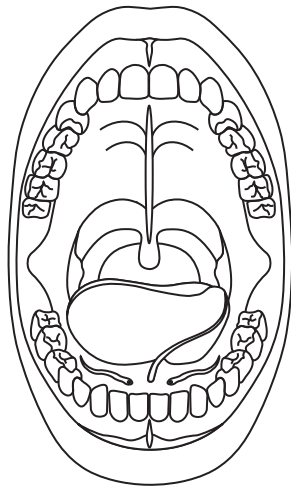

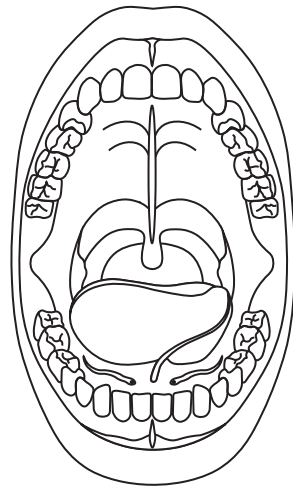

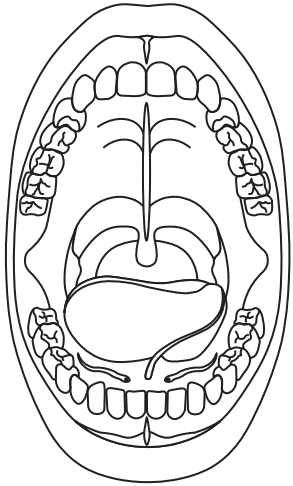

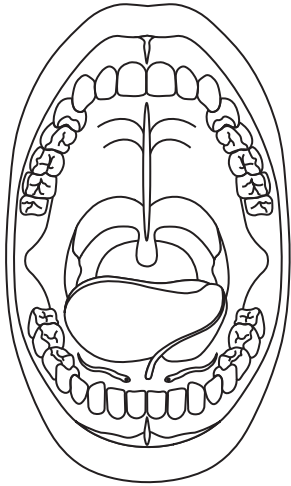

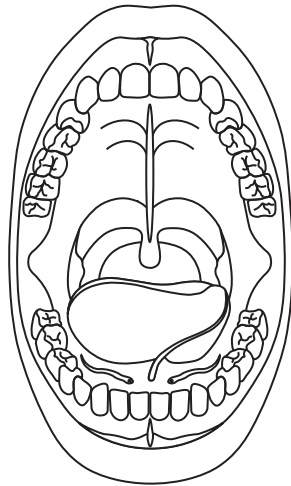

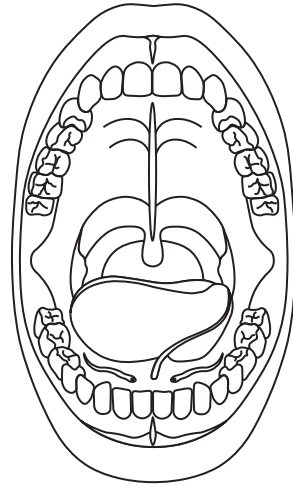

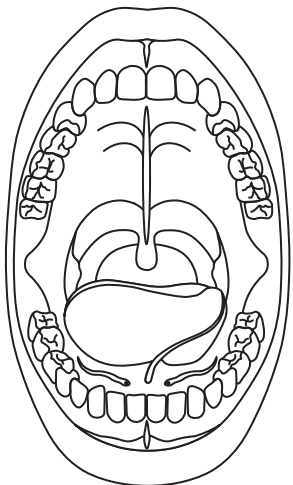

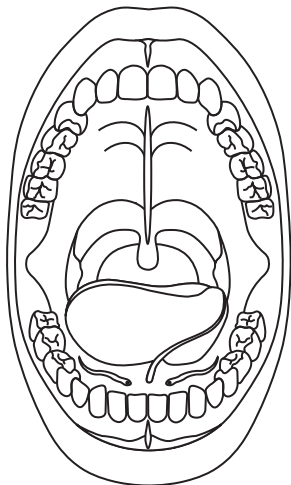

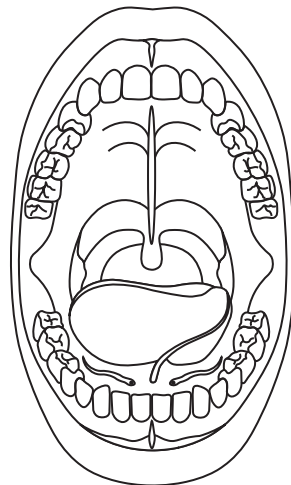

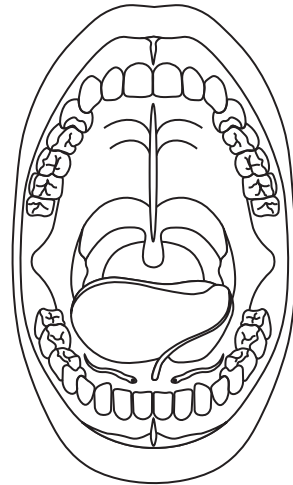

Lateral Incisor

First
Premolar

Second
Premolar

Third
Molar

Vestibule

Duct of
Submandibular
Gland

First
Molar

Canine

Soft
Palate

Hard
Palate

Second
Molar

Central
Incisor